

Journal of Medicinal and Chemical Sciences

Journal homepage: <u>http://www.jmchemsci.com/</u>



**Case Report** 

# Bariatric Surgery in Patient with Atrial Septal Defect and Arrhythmogenic Right Ventricular Dysplasia: an Anesthetic Challenge

# Bondan Irtani Cahyadi\*,1 🕩 , Anas Alatas1 🕩 , Widya Istanto Nurcahyo2 🕩

<sup>1</sup>Department of Anesthesiology and Intensive Care, Faculty of Medicine, Universitas Indonesia, Dr. Cipto Mangunkusumo Hospital, Jakarta, Indonesia <sup>2</sup>Department of Anesthesiology and Intensive Care, Faculty of Medicine, Universitas Diponegaro, Dr. Kari

<sup>2</sup>Department of Anesthesiology and Intensive Care, Faculty of Medicine, Universitas Diponegoro, Dr. Kariadi Hospital, Semarang, Indonesia

#### ARTICLE INFO

#### Article history

Receive: 2023-08-12 Received in revised: 2023-10-06 Accepted: 2023-10-06 Manuscript ID: JMCS-2309-2290 Checked for Plagiarism: **Yes** Language Editor: Dr. Fatima Ramezani Editor who approved publication: Dr. Ali H. Jawad Al-Taie

#### DOI:10.26655/JMCHEMSCI.2024.1.22

### KEYWORDS

Morbidly obese Atrial septal defect Spinal anesthesia Bariatric surgery

#### ABSTRACT

**Introduction:** Quick and smooth recovery after bariatric surgery for morbidly obese patients may pose a challenge to anesthesiologists, especially if there is any cardiac comorbidity. The addition of spinal anesthesia besides general anesthesia is a strategy that can be considered in this procedure.

**Case description:** The 27 y.o. woman with a BMI of 53,8 kg/m<sup>2</sup>, atrial septal defect, and arrhythmogenic right ventricular dysplasia planned for bariatric surgery. The patient received preoxygenation for 24 hours before the day of surgery. After standard bedside monitoring for surgery had been applied, spinal anesthesia was administered at lumbal level L1–L2. General anesthesia was conducted after confirmation of a successful neuraxial block. Modifications of the surgical technique include low-flow CO<sub>2</sub> insufflation. An episode of hypotension occurred once during the procedure and has been treated successfully with a 10 mg ephedrine bolus. Ventricle extrasystole appeared several times, but resolved with increasing oxygen fraction. Before extubation, infiltration of bupivacaine was done on a surgical wound. Paracetamol was intravenously administered for analgesia post-surgery. The patient was content with the anesthesia management and returned home without any complications.

**Discussion:** A combination of anesthetic modalities may provide good abdominal relaxation, reduce the intraabdominal pressure during pneumoperitoneum, and reduce the use of muscle relaxants and opioids, which is important to gain optimal results in morbidly obese patients.

**Conclusions:** General anesthesia is widely used for laparoscopic bariatric surgery. The addition of spinal anesthesia in morbidly obese simple left-to-right atrial septal defect patients is still safe and may be a good alternative technique in selected cases.

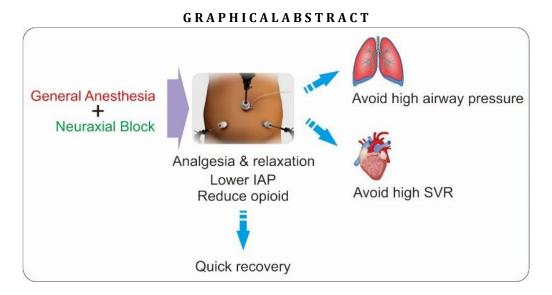

### Introduction

Obesity is a serious health problem that affects all organ systems. Obesity is defined as a disorder of lipid metabolism, characterized by excessive accumulation of fat in adipose tissue [1]. This has many health consequences, including increased risk of diabetes, obstructive sleep apnea, hypertension, dyslipidemia, coronary artery disease, gallbladder disease, osteoarthritis, osteoporosis, socioeconomic and and psychosocial disorders [2, 3]. One of the safe and effective methods for weight loss is bariatric surgery. This method is indicated in the presence of obesity when conservative treatments are ineffective [4, 5].

General anesthesia using volatile anesthetics and neuromuscular blockers is an anesthesia technique that is widely used for bariatric surgery [6]. Morbid obese patients often experience postoperative pulmonary complications after laparoscopic bariatric surgery, as general anesthesia can lead to increased intrapulmonary shunts and atelectasis [7, 8]. Patients with regional anesthesia experienced fewer pulmonary complications when compared with those who received general anesthesia [9]. However, certain side effects, such as more hypotension, shoulder severe discomfort, and requiring a higher sensory level,

may come with regional anesthesia due to the diaphragma irritation, and breathing problems caused by pneumoperitoneum [10]. Combining these two techniques is expected to reduce the disadvantages of each technique and obtain advantages from both.

Laparoscopic sleeve gastrectomy (LSG) is one of the newer options in bariatric surgery. This method provides good results and can be done with a shorter duration [11]. Laparoscopic surgery has its advantages, but it should be noted that like any other surgical method, laparoscopy also carries a potential risk of complications [12]. During abdominal insufflation in laparoscopic, the distended abdomen caused by carbon dioxide insufflation can cause critical hemodynamic alteration and ventilatory change such as increased intra-abdominal pressure and hypercapnia. Increased intra-abdominal pressure further causes hemodynamic deterioration, and then increased afterload and reduced preload will decrease cardiac output, while ventilatory changes include increased peak airway pressure, hypercarbia, and decreased lung compliance. Patients with cardiovascular diseases such as ischemic heart disease, congestive heart failure, valvular heart disease, pulmonary hypertension, and congenital heart disease are more susceptible catastrophic hemodynamic to alteration during pneumoperitoneum [13].

Cahyadi B.I., et al. / J. Med. Chem. Sci. 2024, 7(1) 234-241

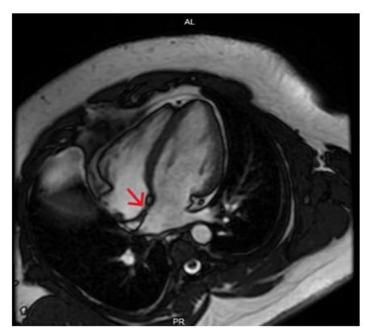

Figure 1: Left to right shunt in secundum atrial septal defect based on Cardiac MRI

The atrial septal defect can lead to several consequences such as pulmonary hypertension, arrhythmias, and thromboembolic events. Anesthesia management in morbidly obese with congenital heart disease is a complex challenge. We reported successful anesthesia management in a case of bariatric surgery in a morbidly obese with atrial septal patient defect and arrhythmogenic right ventricular dysplasia.

# **Case description**

A 27 y.o. woman with 121.4 kg bodyweight, 150 cm height, and a BMI of 53.8 kg/m<sup>2</sup> is scheduled for bariatric surgery. Preoperative history reveals continuous weight gain and frequent nighttime awakenings due to the sudden shortness of breath. prior anesthesia exposures: one for a cesarean section with regional anesthesia and another for sedation during а gastroduodenoscopy, without both complications. Echocardiography results show arrhythmogenic right ventricular dysplasia (ARVD) and a secundum atrial septal defect (ASD) with a left-to-right shunt. Cardiac MRI with contrast also shows a secundum ASD measuring approximately 3 mm (Figure 1), with a jet extending from the left to the right atrium.In addition, focal transmural delayed enhancement is observed at the mid anterior free wall of the right ventricle (RV), along with the mild

reduction in RV ejection fraction (approximately 40.99%) and concentric thickening of the left ventricular (LV) wall.

Twenty-four hours before the surgery, the patient is administered oxygen at 3 lpm via a nasal cannula. In the operating room, routine monitoring includes ECG, oxygen saturation, and a noninvasive blood pressure cuff. A neuraxial block with spinal anesthesia is performed before the induction of general anesthesia. A low-dose injection of bupivacaine (7.5 mg) is administered in the subarachnoid space at the lumbar 1 and 2 levels. Block confirmation is achieved through pinprick testing and Bromage scoring. Once paresthesia is achieved at a supraumbilical level, and the Bromage score is zero, and then the patient is positioned in the RAMP position.

Preoxygenation with 6 lpm of 100% oxygen is carried out for 5 minutes before induction until FiO<sub>2</sub> reaches 80-90%. Anesthesia induction is achieved using propofol 2 mg.kgbw<sup>-1</sup>, fentanyl 1 mcg.kgbw<sup>-1</sup>, and rocuronium 0.6 mg.kgbw<sup>-1</sup> based on lean body weight, with endotracheal intubation facilitated using video laryngoscopy. Capnography is initiated after intubation. Laparoscopic sleeve gastrectomy is then performed, with insufflation of the abdomen using low-flow-rate carbon dioxide gas. Intraabdominal pressure during insufflation ranges from 10 to 12 mmHg (Figure 2).

Cahyadi B.I., et al. / J. Med. Chem. Sci. 2024, 7(1) 234-241

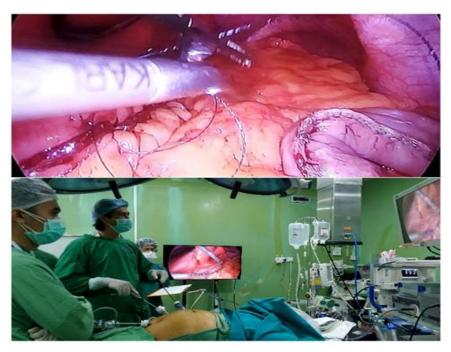

Figure 2: Laparoscopic sleeve gastrectomy can be done under low intraabdominal pressure (10-12 mmHg)

During the surgery, there is one episode of hypotension, which is successfully treated with 10 mg ephedrine administration. The surgery lasts for 2 hours. Furthermore, several instances of ventricular extrasystole improve with an increase in the inspiratory fraction of oxygen on the anesthesia machine ventilator. End-tidal CO<sub>2</sub> on capnography is maintained between 30-35 mmHg. Maintenance anesthesia using sevoflurane and compressed air. There is no additional muscle relaxant or opioid administered until the surgery completion. Postoperative analgesia is provided by injecting bupivacaine and intravenous paracetamol around the surgical incision site. Extubation was performed in the operating theatre, and then monitored in the intensive care unit for a day before being transferred to a regular ward.

Patients with congenital heart disease are vulnerable to hemodynamic changes due to anesthesia and surgery. During laparoscopy, abdominal insufflation can cause a decrease in venous return, hypercarbia, and increased airway pressures. Other changes that occurred include increased pulmonary vascular resistance and reduced pulmonary blood flow [14]. High intraabdominal pressure can further burden the heart.

Insertion of the insufflation needle or trochar is the initial step for laparoscopic surgery, followed by insufflation of peritoneum space with by carbon dioxide (CO<sub>2</sub>) until intraabdominal pressure (IAP) reaches 12 to 15 mm Hg [15]. Increased IAP and hypercarbia are two main occasion of  $CO_2$  insufflation, that impact the cardiorespiratory and renal systems. Aortic compression, inferior vena cava compression, decreased splanchnic and renal blood flow, and diaphragmatic upward displacement are consequences of elevated IAP [16]. Inferior vena cava compression leads to complex venous return and resistance changes [17]. Pneumoperitoneum increases mean arterial pressure (MAP) and systemic vascular resistance (SVR) the final result is decreased cardiac output (CO) [18]. Diaphragmatic upward displacement can increase intrathoracic and airway pressure which can lead to ineffective respiration and reduce carbon dioxide elimination.

Many ASD patients have no obvious symptoms, although most will become symptomatic at some point in their lives. The age of onset of symptoms varies widely and is not solely related to the size of the shunt. Excessive pulmonary blood flow over a long period can cause pulmonary overflow, pulmonary hypertension, and right heart failure. Right atrial dilatation and stretch will give a clinical appearance as arrhythmias, especially atrial fibrillation or flutter [19]. Sympathetic increases such as hypoxia, hypercarbia, and pain, will cause further right heart burden.

In this case, a combination of general anesthesia and subarachnoid block was chosen with the hope that abdominal muscle tone would be more the relaxed, thus keeping increase in intraabdominal pressure relatively low. This was evidenced by intraabdominal pressures during pneumoperitoneum ranging from 10-12 mmHg. Spinal anesthesia provides uniform muscle relaxation, allowing the surgeon to perform laparoscopic procedures with lower intraabdominal pressure, typically 8-10 mm Hg, in non-obese patients [20]. The level of muscle relaxation achieved with spinal anesthesia cannot be attained in general anesthesia, even with the use of relaxant drugs, without undesirable depression of respiratory and circulatory functions [21].

Spinal anesthesia also gives good analgesia, reduces the need for muscle relaxants, and minimizes opioid requirements. Therefore, in obese patients, this strategy is advantageous as it allows for immediate spontaneous breathing and reducing early extubation postoperative pulmonary complications. Minimal opioid use preserves gastrointestinal peristalsis, preventing postoperative ileus. When used as an adjunct to general anesthesia, spinal anesthesia reduces postoperative pain and opioid consumption after laparoscopic procedures [22]. In this case, postoperative analgesia is effectively managed with intravenous paracetamol and peri-incisional bupivacaine infiltration.

The spinal anesthesia dosage is modified using a low dose of bupivacaine to ensure patient tolerance, especially in cases like this with an atrial septal defect. Low-dose bupivacaine (7.5 mg) has been reported as safe for patients with ASD and pulmonary hypertension undergoing non-cardiac surgery [23, 24]. With low-dose bupivacaine, peripheral vascular resistance does not decrease drastically, which can help reduce the workload on the heart. Perioperative changes in systemic vascular resistance (SVR) can have significant implications in patients with ASD [25]. In this case, there was one episode of

hypotension that was successfully treated with ephedrine.

Despite several advantages of spinal anesthesia in this patient, morbid obesity poses a complication for spinal anesthesia. The patient's large abdomen makes it challenging to position for regional anesthesia. In this case, the patient was asked to sit with their legs hanging off the side of the operating table to facilitate the anesthesiologist during spinal needle insertion. Pre-procedural ultrasound-guided neuraxial anesthesia can help identify landmarks for neuraxial puncture and increase successful attempts.

Another comorbidity in this case is arrhythmogenic right ventricular dysplasia (ARVD). ARVD is a rare type of cardiomyopathy characterized by right ventricular dysfunction and ventricular arrhythmias [26]. It was diagnosed based on echocardiography and cardiac MRI findings in this case. ARVD pathology involves the diffuse or segmental loss of right ventricular myocytes by replacing fibrofatty tissue and thinning the right ventricular wall. The clinical spectrum of ARVD can range from asymptomatic presentation detected during family screening to sudden cardiac death.

Perioperative optimization plays a crucial role in ARVD cases, and one measure that can be taken is perioperative preoxygenation. This is especially important in morbidly obese patients who have a low functional residual capacity, as they are prone to rapid desaturation, which can accelerate cardiac dysfunction. Propofol is suitable for the induction and maintenance of anesthesia in patients with ARVD. Rocuronium has virtually no cardiovascular side effects and can be safely used in patients with ARVD [27]. If regional anesthesia is used, avoiding large doses of bupivacaine is advisable to reduce the risk of potential cardiac toxicity. Careful selection of opioid analgesia is recommended, with fentanyl considered as a safe option [28].

### Conclusion

The advantages of combining spinal and general anesthesia in laparoscopic surgery are significant,

especially for patients with congenital heart disease undergoing bariatric surgery.

## **Conflict of Interest**

The authors reported no potential conflict of interest in this article.

# Funding

This research received no specific grant from public, commercial, or not-for-profit funding agencies.

# Authors' Contributions

All authors contributed to data analysis, drafting, and revising of the article and agreed to be responsible for all aspects of this work.

# ORCID

Bondan Irtani Cahyadi <u>https://orcid.org/0000-0003-3797-5779</u> Anas Alatas <u>https://orcid.org/0000-0002-7034-3645</u> Widya Istanto Nurcahyo <u>https://orcid.org/0000-0001-7534-0905</u>

### References

[1]. a) Ali I.T., Haddad, N.I.A., Hussein, E.A., Correlation of Serum Adiponectin and C-reactive protein with Other Biochemical Parameters in Iraqi Pregnant Women, Chemical Metodologies, 2022 [Crossref], [Publisher]; b) Mehdinavaz Aghdam A., Rousta F., Determination of Risk Factors for Cholelithiasis in Patients with Morbid Obesity, Eurasian Journal of Science and Technology, 2023, 3:104 [Crossref], [Publisher]; c) Amini A., Shahpoori Arani H., Milani Fard M., Medical tourism industry: A systematic review on its principles, sequels, and ethical issues, Eurasian Journal of Science and Technology, 2022, **2**:139 [Crossref], [Google Scholar], [Publisher]; d) Sangy S., Miryousefiata S.F., The Effects of Physical Exercise on the Immune System, Eurasian Journal of Science and Technology, 2021, **1**:252 [<u>Crossref</u>], [<u>Publisher</u>]; e) Korbag S.,Korbag, I., A Short Review on Effects of Bisphenol A and Its Analogues on Endocrine System, Journal of Chemical Reviews, 2023, 5:380 [Crossref], [Publisher]

[2]. Panel C. Gastrointestinal surgery for severe obesity, *Annals of Internal Medicine*, 1991, **115**:956 [Crossref], [Google Scholar], [Publisher]
[3]. Lucky M.H., Baig S., The vitamin D receptor (VDR) gene polymorphisms Fok1 in obese Pakistanis-a preliminary report, *Int J Adv Biol Biom Res*, 2014, **2**:2569 [Google Scholar], [Publisher]

[4]. Teixeira A., El Kommos A., Bolsegui M.L., in Duodenal Switch and Its Derivatives in Bariatric and Metabolic Surgery: A Comprehensive Clinical Guide 201, 2023 [Google Scholar], [Publisher]

[5]. Kissler H.J., Settmacher U. Bariatric Surgery to Treat Obesity, *Seminars in Nephrology*, 2013, **33**:75 [Crossref], [Google Scholar], [Publisher]

[6] Brolin R.E., Bariatric surgery and long-term control of morbid obesity, *Jama*, 2002, **288**:2793 [Google Scholar], [Publisher]

[7]. Reinius H., Jonsson L., Gustafsson S., Sundbom M., Duvernoy O., Pelosi P., Hedenstierna G., Freden F., Prevention of atelectasis in morbidly obese patients during general anesthesia and paralysis: a computerized tomography study, *The Journal of the American Society of Anesthesiologists*, 2009, **111**:979 [Crossref], [Google Scholar], [Publisher]

[8]. Ocak Serin S., Işıklar A., Karaören G., El-Khatib M.F., Caldeira V., Esquinas A. Atelectasis in Bariatric Surgery: Review Analysis and Key Practical Recommendations. *Turk J Anaesthesiol Reanim.*, 2019, **47**:431 [Google Scholar], [Publisher]

[9]. Pedersen T., Viby-Mogensen J., Ringsted C., Anaesthetic practice and postoperative pulmonary complications, *Acta Anaesthesiologica Scandinavica*, 1992, **36**:812 [Crossref], [Google Scholar], [Publisher]

[10]. Bajwa S.J.S., Kulshrestha A., Anaesthesia for laparoscopic surgery: General vs regional anaesthesia, *Journal of minimal access surgery*, 2016, **12**:4 [Crossref], [Google Scholar], [Publisher]

[11]. Laparoscopic Sleeve Gastrectomy Overview [Publisher]

[12]. Targarona E.M., Balagué C., Knook M.M., Trías M. Laparoscopic surgery and surgical infection. *British Journal of Surgery*, 2000, **87**:536 [Crossref], [Google Scholar], [Publisher] [13]. Atkinson T.M., Giraud G.D., Togioka B.M., Jones D.B., Cigarroa J.E., Cardiovascular and ventilatory consequences of laparoscopic surgery, *Circulation*, 2017, **135**:700 [<u>Crossref</u>], [<u>Google Scholar</u>], [<u>Publisher</u>]

[14]. Taylor K.L., Holtby H., Macpherson B., Laparoscopic surgery in the pediatric patient post Fontan procedure, *Pediatric Anesthesia*, 2006, **16**:591 [<u>Crossref</u>], [<u>Google Scholar</u>], [<u>Publisher</u>]

[15]. Cunningham A.J. Anesthetic implications of laparoscopic surgery, *Yale Journal of Biology and Medicine*, 1998, **71**:551 [Google Scholar], [Publisher]

[16]. O'Malley C., Cunningham A.J., Physiologic changes during laparoscopy, *Anesthesiology Clinics of North America*, 2001, **19**:1 [<u>Crossref</u>], [<u>Google Scholar</u>], [<u>Publisher</u>]

[17]. Kashtan J., Green J.F., Parsons E.Q., Holcroft
J.W., Hemodynamic effects of increased
abdominal pressure, *Journal of Surgical Research*,
1981, **30**:249 [Crossref], [Google Scholar],
[Publisher]

[18]. O'leary E., Hubbard K., Tormey W., Cunningham A., Laparoscopic cholecystectomy: haemodynamic and neuroendocrine responses after pneumoperitoneum and changes in position, *British journal of anaesthesia*, 1996, **76**:640 [Crossref], [Google Scholar], [Publisher]

[19]. Webb G., Gatzoulis M.A., Atrial septal defects in the adult: recent progress and overview, *Circulation*, 2006, **114**:1645 [<u>Crossref</u>], [<u>Google</u> <u>Scholar</u>], [<u>Publisher</u>]

[20]. Sinha R., Gurwara A., Gupta S., Laparoscopic surgery using spinal anesthesia, *JSLS: Journal of the Society of Laparoendoscopic Surgeons*, 2008, **12**:133 [Google Scholar], [Publisher]

[21]. Scarborough R.A., Spinal anesthesia from the surgeon's standpoint, *Journal of the American* 

*Medical Association*, 1958, **168**:1324 [Google Scholar], [Publisher]

[22]. Antunes M., Baumgärtel A., Gjessing P.F., Ytrebø L.M., Spinal Anaesthesia as an Adjunct to General Anaesthesia for Laparoscopic Abdominoperineal Rectal Amputation, *Journal of Pain Research*, 2023, 1855 [Crossref], [Google Scholar], [Publisher]

[23]. Bolabandi R., Akash S., Bagalkotkar N., Anesthetic management of a parturient with large atrial septal defect and mild pulmonary hypertension, *Medica*, 2019, **8**:37 [Google Scholar], [Publisher]

[24]. Madaan V., Gupta R., Anaesthetic management of a case of large ASD with severe pulmonary hypertension—case presentation, *Ain-Shams Journal of Anesthesiology*, 2022, **14**:32 [Crossref], [Google Scholar], [Publisher]

[25]. Siu S.C., Sermer M., Colman J.M., Alvarez A.N., Mercier L.A., Morton B.C., Kells C.M., Bergin M.L., Kiess M.C., Marcotte F., Prospective multicenter study of pregnancy outcomes in women with heart disease, *Circulation*, 2001, **104**:515 [<u>Crossref</u>], [<u>Google Scholar</u>], [<u>Publisher</u>]

[26]. Dalal D., Nasir K., Bomma C., Prakasa K., Tandri H., Piccini J., Roguin A., Tichnell C., James C., Russell S.D., Arrhythmogenic right ventricular dysplasia: a United States experience, *Circulation*, 2005, **112**:3823 [<u>Crossref</u>], [<u>Google Scholar</u>], [<u>Publisher</u>]

[27]. Fontaine G., Gallais Y., Fornes P., Hebert J.-L.,
Frank R., Arrhythmogenic right ventricular dysplasia/cardiomyopathy, *The Journal of the American Society of Anesthesiologists*, 2001, **95**:250 [Crossref], [Google Scholar], [Publisher]

[28]. Blaskovics I., Valchanov K., Anaesthesia for patients with arrhythmogenic right ventricular dysplasia, *World Journal of Anesthesiology*, 2016, **5**:44 [<u>Crossref</u>], [<u>Google Scholar</u>], [<u>Publisher</u>]

### HOW TO CITE THIS ARTICLE

Bondan Irtani Cahyadi\*, Anas Alatas, Widya Istanto Nurcahyo, Bariatric Surgery in Patient with Atrial Septal Defect and Arrhythmogenic Right Ventricular Dysplasia: an Anesthetic Challenge. *J. Med. Chem. Sci.*, 2024, 7(1) 234-241. DOI: <u>https://doi.org/10.26655/JMCHEMSCI.2024.1.22</u> URL: <u>https://www.jmchemsci.com/article 181641.html</u>